

**MEDWALE MEDICAL CENTRE**

#47-10-20, Flat No: 204, Second Floor, Dwaraka Plaza, Dwarakanagar Main Road, Visakhapatnam - 530016

Tel: 0891 - 4859140

Website: www.medwalemedicalcentre.comEmail: info@medwalemedicalcentre.com**MEDICAL REPORT**

Name: **JANAKI RAO BEHERA** Sex: **MALE**
Date of Birth: **22/03/2004** Passport No.: **Z6973106**
Rank: **ASST. DRILLER** Serial No: **JB111070106**
Home Address: **BARANGA-AT/PO, JARADA-PS, BERHAMPUR,**
ODISHA-761006.

Company Name: **SINOPEC****Medical Examination :**

Height	Weight	BMI	Blood Pressure in mm of Hg	Pulse-beats/min	Resp. Rate/min	General Appearance					
173	80	26.7	100/80	83	16	NORMAL					
Distant Vision	Uncorrected	Corrected	Field of Vision	Audiometry	KHz	500	1000	2000	3000	4000	6000
Right Eye	6/6	6/6	Normal	Right Ear	db	-	-	-	-	-	-
Left Eye	6/12	6/6	Abnormal	Left Ear	db	-	-	-	-	-	-
Color Vision	Ishihara	✓ Normal	Abnormal	Hearing		Normal Voice			Whispered Voice		
	Other	✓ Normal	Abnormal	Right Ear		06 MTS			05 MTS		
				Left Ear		06 MTS			05 MTS		

Systemic Examination	Normal	Abnormal	Notes		Normal	Abnormal
Head & Neck	✓			 Respiratory System	✓	
Eyes	✓			Cardiovascular System	✓	
Ear / Nose / Throat	✓			Per Abdomen	✓	
Teeth / Oral Cavity	✓			Genito-urinary System	✓	
Musculo-Skeletal System	✓			Others	✓	
Nervous System	✓			Hernia / Hydrocoele	✓	
Reflexes	✓			Varicose Veins	✓	
Skin	✓			Fissure/Fistula/Piles	✓	
NOTES						

NOTES						
Investigations :						
BLOOD	Result	Normal	URINE	Result	ADDITIONAL TESTS	
Heamoglobin	14.3	13-18 gm/dl	ALBUMIN	Absent	STOOL ROUTINE	
Total WBC	8400		SUGAR	Absent	HEMINTHES	-
Platelet Count	261000		SEROLOGY		GIARDIA	-
MALARIA	ABSENT		HIV 1 and 2	NEGATIVE	BILHARZIASIS	-
MICROFILARIA	ABSENT		Hbs Ag.	NEGATIVE	SALMONELLA	-
BIOCHEMISTRY			Anti HCV	-	SHEGELLA	-
Fasting Blood Sugar	89	70 - 110 mg/dl	VDRL	NEGATIVE	CHOLERA	-
Creatinine	-	0.7 - 1.4 mg/dL	CHEST X -RAY	LUNGS,PLEURA AND HEART NAD		
Urea	-	17 - 43 mg/dL	ECG	WNL		

I undersigned, Dr. Ramya Patchigolla Certify that Mr. JANAKI RAO BEHERA

☒ **FIT**☐ **UNFIT**

THE PERSON FOUND FIT IN THE EXAM

Date of medical: **13-Jul-2024**
(Day/Month/Year)**Examining Physician Stamp:**

Dr. RAMYA PATCHIGOLLA MBBS
APPROVED BY DG SHIPPING (GOI)
REGD. No.(APMC) 77711
47-10-20, 2nd Floor, Dwaraka Plaza
Dwarakanagar, Andhra Pradesh - 530016
SEASIDE MEDWALE MEDICAL CENTRE

This Certificate is valid till **12-Jul-2025**

Candidate Signature: _____

Examining Physician Signature: _____

HE / SHE is FIT for the above mentioned job



MEDWALE

MEDICAL CENTRE

Patient Name : Mr.JANAKI RAO BEHERA
Ref By : Dr. Ramya Patchigolla
Location : Vizag

Report Date : 12-Jul-2024
Age/Sex : 39 Year / Male

VISION TEST RESULT

		RIGHT EYE	LEFT EYE	BOTH EYES	RESULTS
Distant Vision	Unaided	6/6	6/12	6/6	Normal
	Aided	6/6	6/6	6/6	Normal
Near Vision	Unaided	N/7	N/7	N/7	Normal
	Aided	N/5	N/5	N/5	Normal
Field of Vision	Horizontal Plane	Normal	Normal	Normal	Normal
	Vertical Plane	Normal	Normal	Normal	Normal

*** END OF REPORT ***

Dr. Ramya Patchigolla



47-10-20, 2nd Floor, Dwaraka Plaza, Dwarakanagar, Visakhapatnam - 530016
Email: info@medwalemedicalcentre.com Phone: + 91 - 9963422824
Website: www.medwalemedicalcentre.com



MEDWALE

MEDICAL CENTRE

Patient Name : Mr. JANAKI RAO BEHERA
Ref By : Dr. Ramya Patchigolla
Location : Vizag

Report Date : 12-Jul-2024
Age/Sex : 39 Year / Male

X - RAY REPORT

X-Ray No : 1785

Investigation : Chest PA View.

Bony thoracic cage is normal.

Cardiac silhouette appears normal in size and configuration.

Both lungs shows equal translucency and normal vasculature.

No evidence of any active parenchymal lesion seen.

Impression :
Normal Chest X-Ray.

*** END OF REPORT ***

Dr. Ramya Patchigolla



47-10-20, 2nd Floor, Dwaraka Plaza, Dwarakanagar, Visakhapatnam - 530016
Email: info@medwalemedicalcentre.com Phone: + 91 - 9963422824
Website: www.medwalemedicalcentre.com



MEDWALE

MEDICAL CENTRE

Patient Name : Mr. JANAKI RAO BEHERA
Ref By : Dr. Ramya Patchigolla
Location : Vizag

Report Date : 12-Jul-2024
Age/Sex : 39 Year / Male

ECG REPORT

Investigation : ECG

Sinus Rhythm

Normal ECG

Impression :
Normal ECG.

*** END OF REPORT ***

Dr. Ramya Patchigolla





MEDWALE

MEDICAL CENTRE

Patient Name : Mr. JANAKI RAO BEHERA
Ref By : Dr. Ramya Patchigolla
Location : Vizag

Report Date : 12-Jul-2024
Age/Sex : 39 Year / Male

COMPLETE BLOOD COUNT

<u>INVESTIGATION</u>	<u>OBSERVED VALUE</u>	<u>UNITS</u>	<u>REFERENCE RANGE</u>
RBC PARAMETERS			
Haemoglobin	14.3	gm/dl	11.5-15 gm/dl
Total R.B.C. Count	4.6	mill/cu.mm	4.5-5.5 mill/cu.mm
PCV/HCT	43.0	%	42-55%
MCV	83.0	fl	80-96 fl
MCH	30.0	pg	27-33 pg
MCHC	32.0	%	32-36%
RDW	13.5	%	11.5-14.5%
WBC PARAMETERS			
Total W.B.C. Count	8400	per cu.mm	4000-11000/cu.mm
Neutrophils	58	%	40-70%
Lymphocytes	34	%	20-40%
Monocytes	06	%	0-8%
Eosinophils	02	%	0-7%
Basophils	00	%	0-2%
PLATELET PARAMETERS			
Platelet Count	261000	per cu.mm	150000-450000/cu.mm
MPV (Mean Platelet Volume)	7.0	fl	6-11 fl
PCT (Platelet Crit)	0.2	%	0.1-0.2%
PDW (Platelet Distribution Width)	15.0	%	15-17%

*** END OF REPORT ***

Kindly Correlate with clinical conditions.

Remark : ---

Pathologist


MOIC

Lab Technician



47-10-20, 2nd Floor, Dwaraka Plaza, Dwarakanagar, Visakhapatnam - 530016

Email: info@medwalemedicalcentre.com Phone: + 91 - 9963422824

Website: www.medwalemedicalcentre.com



MEDWALE

MEDICAL CENTRE

Patient Name : Mr. JANAKI RAO BEHERA
Ref By : Dr. Ramya Patchigolla
Location : Vizag

Report Date : 12-Jul-2024
Age/Sex : 39 Year / Male

URINE ROUTINE

<u>INVESTIGATION</u>	<u>OBSERVED VALUE</u>	<u>UNITS</u>	<u>REFERENCE RANGE</u>
Colour	PALE YELLOW		PALE YELLOW
Appearance	CLEAR		CLEAR
Specific Gravity	1.005		1.01
pH	ACIDIC		ACIDIC
Odour	AROMATIC		AROMATIC
Proteins (UR)	ABSENT		ABSENT
Sugar	ABSENT		ABSENT
Bile Salts	ABSENT		ABSENT
Bile Pigments	ABSENT		ABSENT
Ketones (UR)	ABSENT		ABSENT
Occult Blood	ABSENT		ABSENT
Urobilinogen(UR)	NORMAL		ABSENT
Pus Cells (UR)	2-3/hpf	/hpf	2-3/hpf
Epithelial Cells	1-2/hpf	/hpf	1-2/hpf
Casts (UR)	ABSENT		ABSENT
Crystals	ABSENT		ABSENT
Bacteria (UR)	ABSENT		ABSENT
Others (UR)	ABSENT		ABSENT

*** END OF REPORT ***

Kindly Correlate with clinical conditions.
Remark : ---

Pathologist


MOIC

Lab Technician



47-10-20, 2nd Floor, Dwaraka Plaza, Dwarakanagar, Visakhapatnam - 530016
Email: info@medwalemedicalcentre.com Phone: + 91 - 9963422824
Website: www.medwalemedicalcentre.com



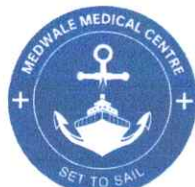

MEDWALE

MEDICAL CENTRE

Patient Name : Mr. JANAKI RAO BEHERA
Ref By : Dr. Ramya Patchigolla
Location : Vizag

Report Date : 12-Jul-2024
Age/Sex : 39 Year / Male

GLUCOSE

<u>INVESTIGATION</u>	<u>OBSERVED VALUE</u>	<u>UNITS</u>	<u>REFERENCE RANGE</u>
Blood Sugar (Fasting)	89	mg/dl	70-110 mg/dl

*** END OF REPORT ***

Kindly Correlate with clinical conditions.
Remark : ---

Pathologist

MOIC

Lab Technician



47-10-20, 2nd Floor, Dwaraka Plaza, Dwarakanagar, Visakhapatnam - 530016
Email: info@medwalemedicalcentre.com Phone: + 91 - 9963422824
Website: www.medwalemedicalcentre.com



MEDWALE

MEDICAL CENTRE

Patient Name : Mr. JANAKI RAO BEHERA
Ref By : Dr. Ramya Patchigolla
Location : Vizag

Report Date : 12-Jul-2024
Age/Sex : 39 Year / Male

SEROLOGY

<u>INVESTIGATION</u>	<u>OBSERVED VALUE</u>	<u>UNITS</u>	<u>REFERENCE RANGE</u>
HIV I & II	Negative		
Hepatitis B (HbsAg)	Negative		
VDRL	Negative		

Method : Rapid Plasma Reagin

Test done with known positive & negative controls.

*** END OF REPORT ***

Kindly Correlate with clinical conditions.

Remark : ---

Pathologist


MOIC

Lab Technician



47-10-20, 2nd Floor, Dwaraka Plaza, Dwarakanagar, Visakhapatnam - 530016
Email: info@medwalemedicalcentre.com Phone: + 91 - 9963422824
Website: www.medwalemedicalcentre.com



MEDWALE

MEDICAL CENTRE

Patient Name : MR. JANAKI RAO BEHERA

Age / Gender : 39 years / Male

Patient ID : 22349

Source : self

Referral : MEDWALE

Collection Time : Jul 13, 2024, 02:20 p.m.

Reporting Time : Jul 15, 2024, 01:49 p.m.

Sample ID :



003419524

Test Description	Value(s)	Reference Range
<u>Microfilaria Detection</u>		
MicroFilaria Detection	Negative for Microfilaria	

Interpretation:

The detection of microfilaria is done to diagnose Filariasis disease and other conditions caused by the microfilaria worm like Lymphangitis, Lymphadenitis, Elephantiasis and Tropical eosinophilia. If no microfilaria are detected in blood, then the possibility of filariasis can be ruled out. If microfilaria are detected in the blood, then the filariasis disease is confirmed.

****END OF REPORT****

Dr. Vinakoti Ashok Kumar
Lab Director

Dr. B. MANJULA
CONSULTANT MICROBIOLOGY, MD

Scan to Validate



47-10-20, 2nd Floor, Dwaraka Plaza, Dwarakanagar, Visakhapatnam - 530016

Email: info@medwalemedicalcentre.com Phone: + 91 - 9963422824

Website: www.medwalemedicalcentre.com



MEDWALE

MEDICAL CENTRE

Patient Name : MR. JANAKI RAO BEHERA

Age / Gender : 39 years / Male

Patient ID : 22349

Source : self

Referral : MEDWALE

Collection Time : Jul 13, 2024, 02:20 p.m.

Reporting Time : Jul 15, 2024, 01:49 p.m.

Sample ID :



003419524

Test Description	Value(s)	Reference Range
------------------	----------	-----------------

Malarial Parasite Identification

Malaria Parasite

Not Detected

Not Detected

Method : Microscopy

END OF REPORT

Dr. Vinakoti Ashok Kumar
Lab Director

Dr. B. MANJULA
CONSULTANT MICROBIOLOGY, MD

Scan to Validate



47-10-20, 2nd Floor, Dwaraka Plaza, Dwarakanagar, Visakhapatnam - 530016

Email: info@medwalemedicalcentre.com Phone: + 91 - 9963422824

Website: www.medwalemedicalcentre.com

Patient:

JANAKI RAO B

.....
39 year / M
175 cm / 80 kg

HR 77/min

Axis:

P 42 °
QRS 0 °
T 7 °

Intervals:
RR 783 ms
P 104 ms
PR 146 ms
QRS 86 ms
QT 384 ms
QTc 436 ms

SINUS RHYTHM

LEFTWARD AXIS
OTHERWISE NORMAL ECG

5.62

P (II) 0.11 mV
S (V1) -0.67 mV
R (V5) 1.51 mV
Sokol. 3.13 mV

10 mm/mV

aVR

V1

aVL

V2

aVF

V3

II

II

25 mm/s

0.05-35Hz F50 55F 5BS

Fr 12-JUL-24 13:09:24

MEDWALE MEDICAL CENTRE

AT-2plus 4.14 CM

SCHILLER

Part No.2.157025M

CE 0123

LBE



WNL
10 mm/mV

